

بِسْمِ اللَّهِ الرَّحْمَنِ الرَّحِيمِ

**Secretory otitis Media**

**Illustrative Images for otoscopic findings**

**Presented to 4th year medical students**

## Secretory OM

- Serous Effusion
- Retracted TM
- Amber yellow color of TM



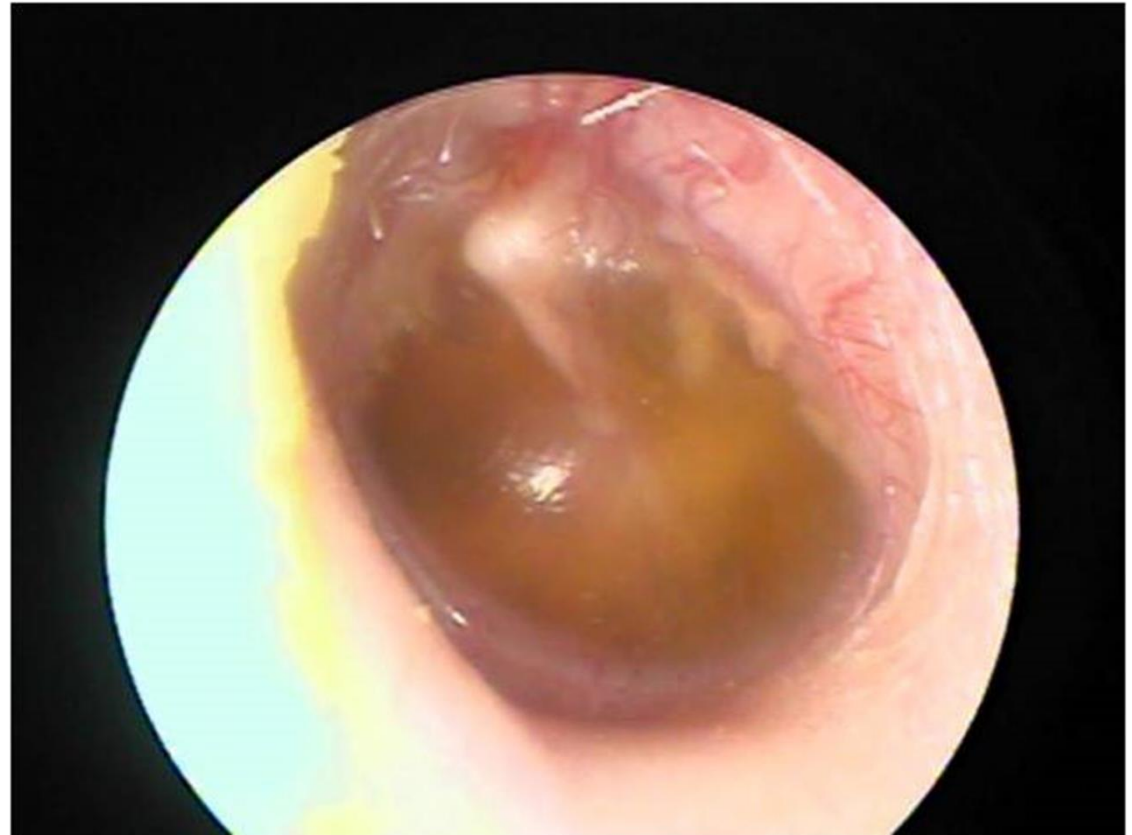

## Secretory OM

- Retracted TM
- Air Bubbles
- Yellow Tinge



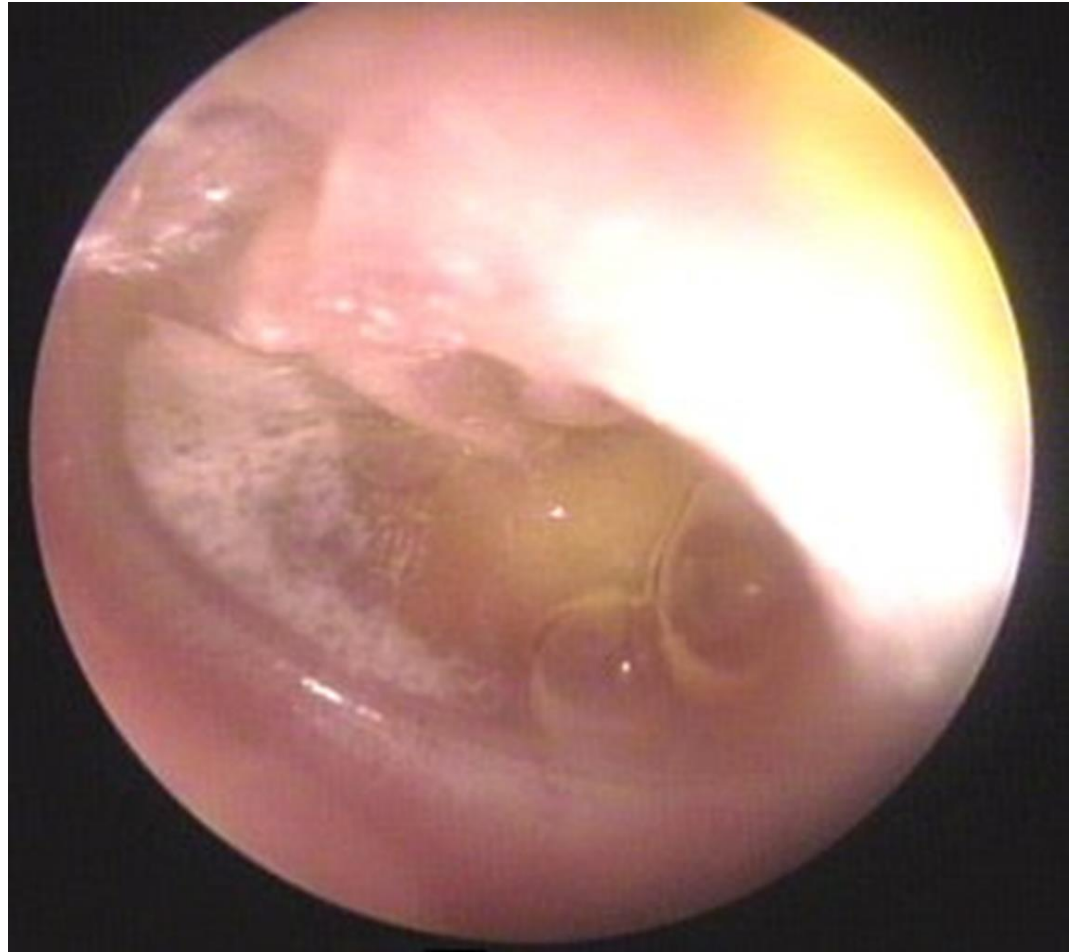

## Secretory OM

- Retracted TM
- Air Bubbles
- Yellow Tinge



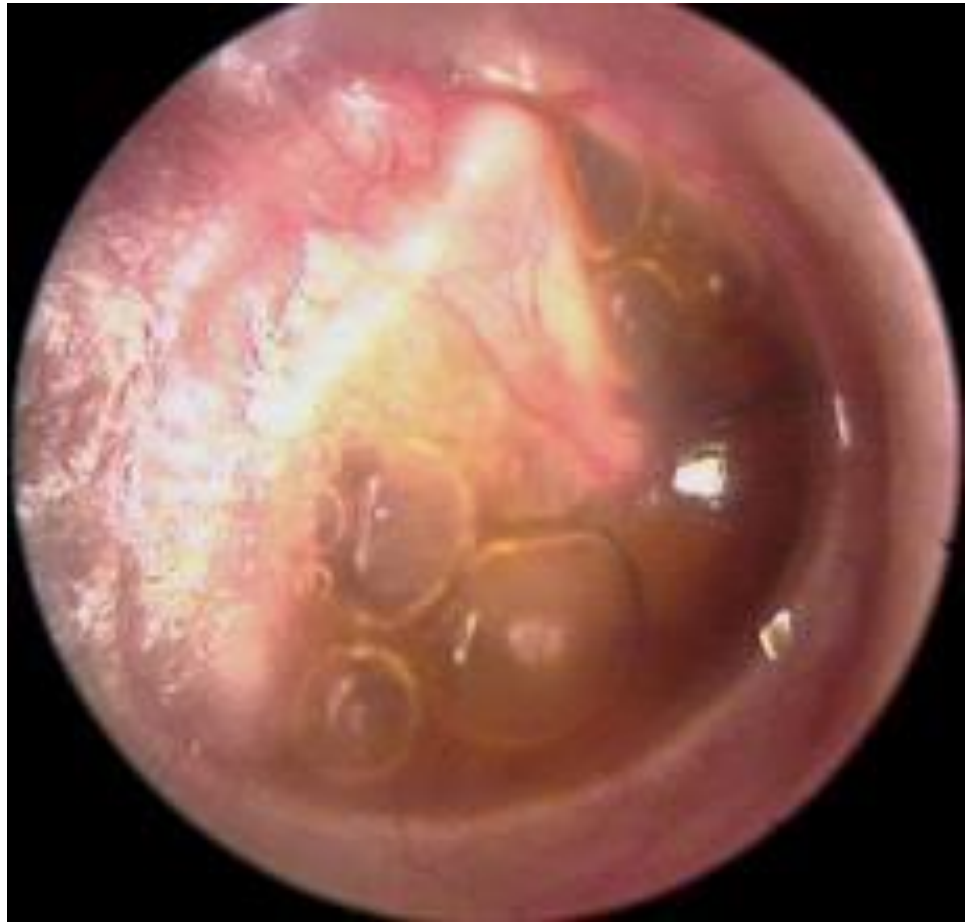

## Secretory OM

- Retracted TM
- Air Bubbles
- Dark coloration of TM



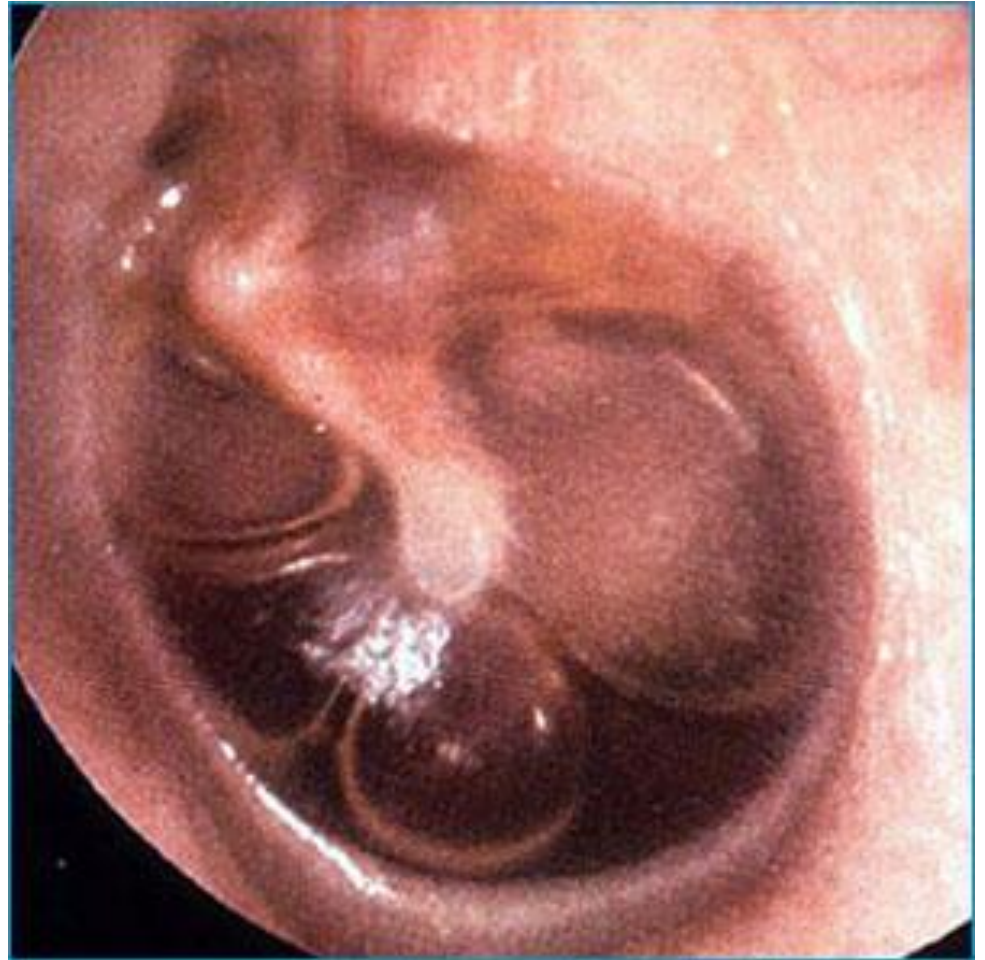

## Secretory OM

- Retracted TM
- Distorted cone of light
- Dark coloration of TM





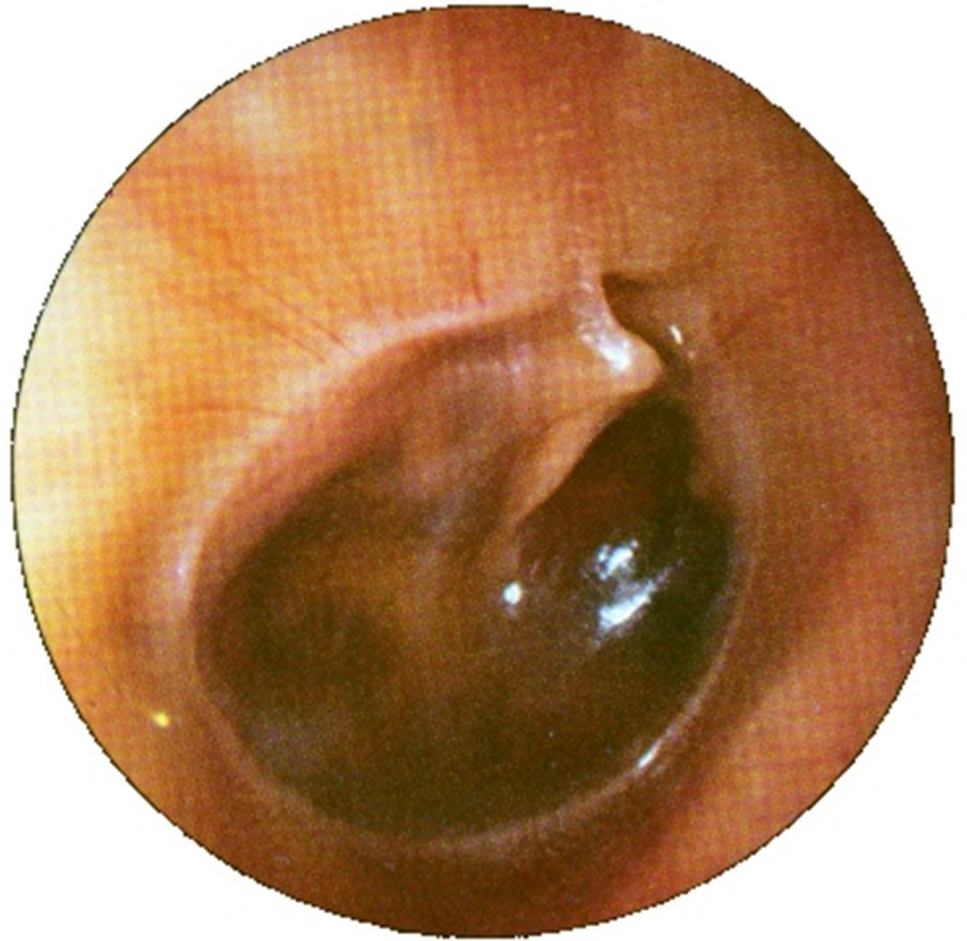

## Secretory OM

- Grommet Tube





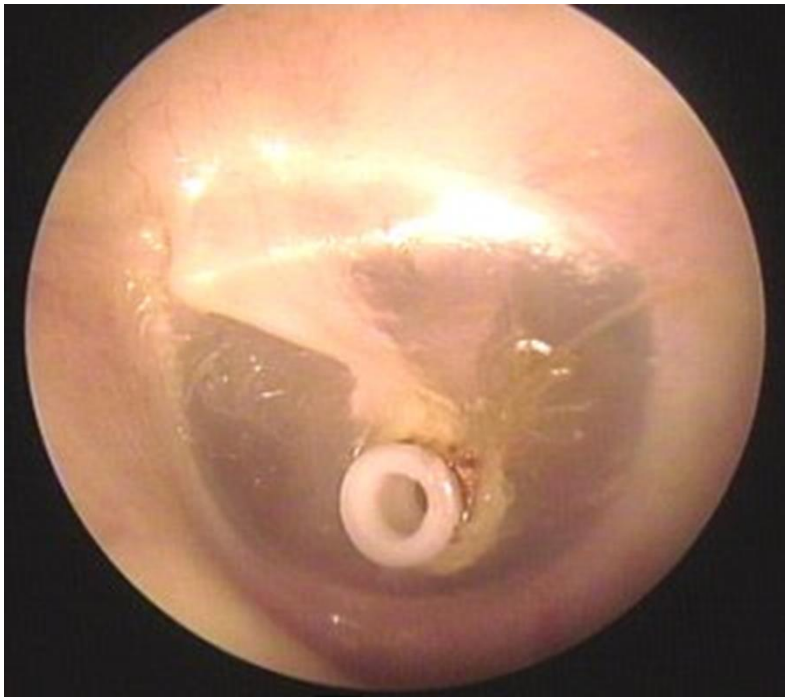

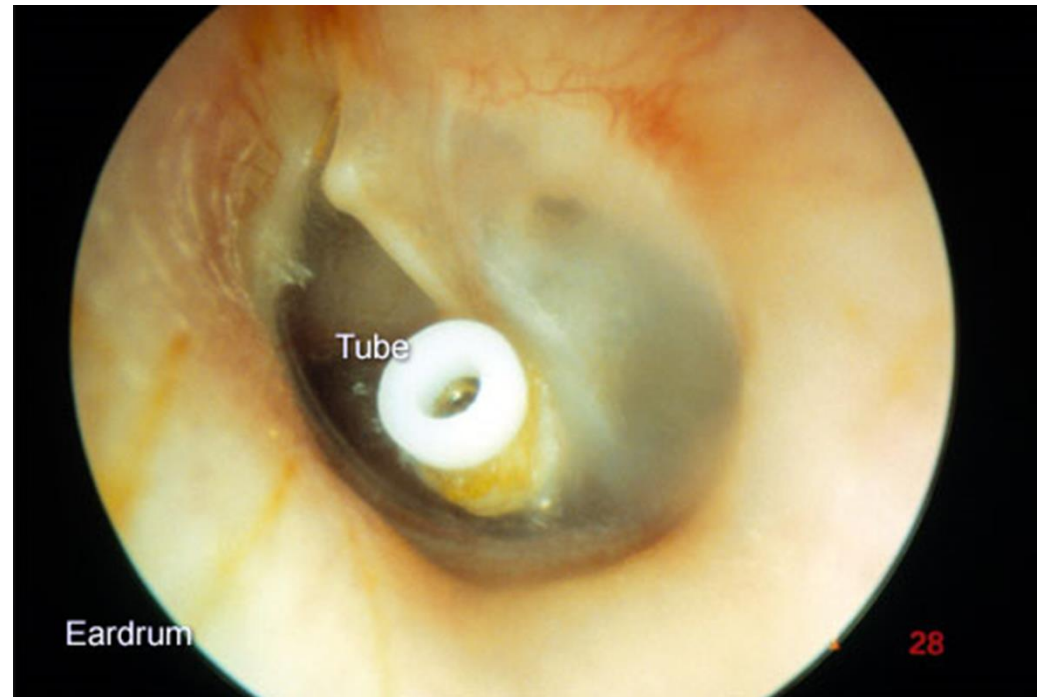

# Adhesive OM

- Retraction pocket



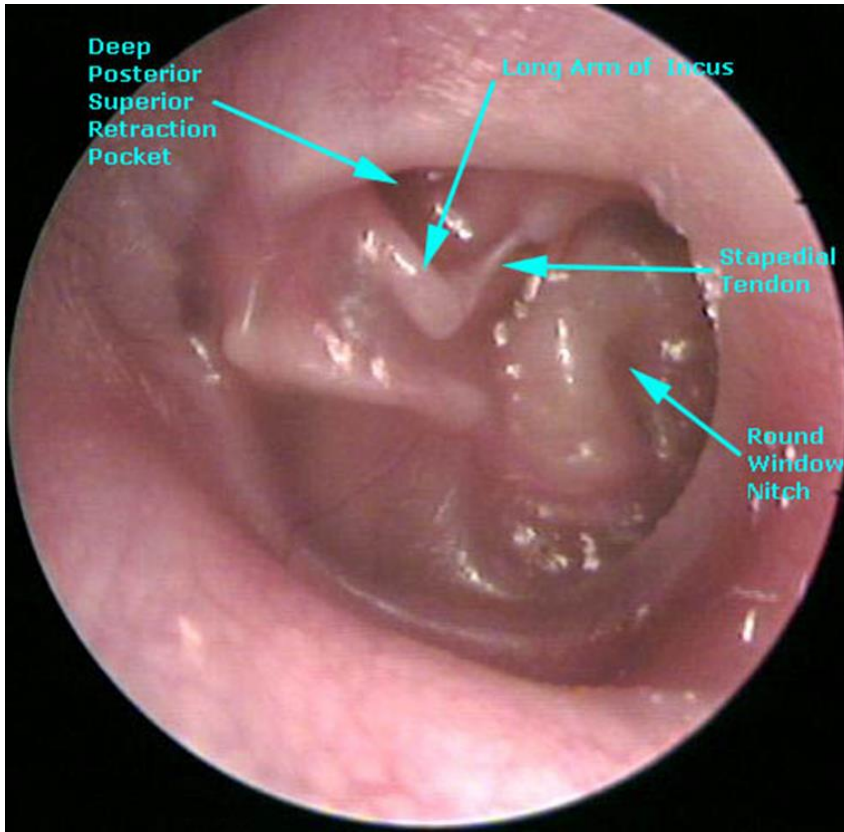

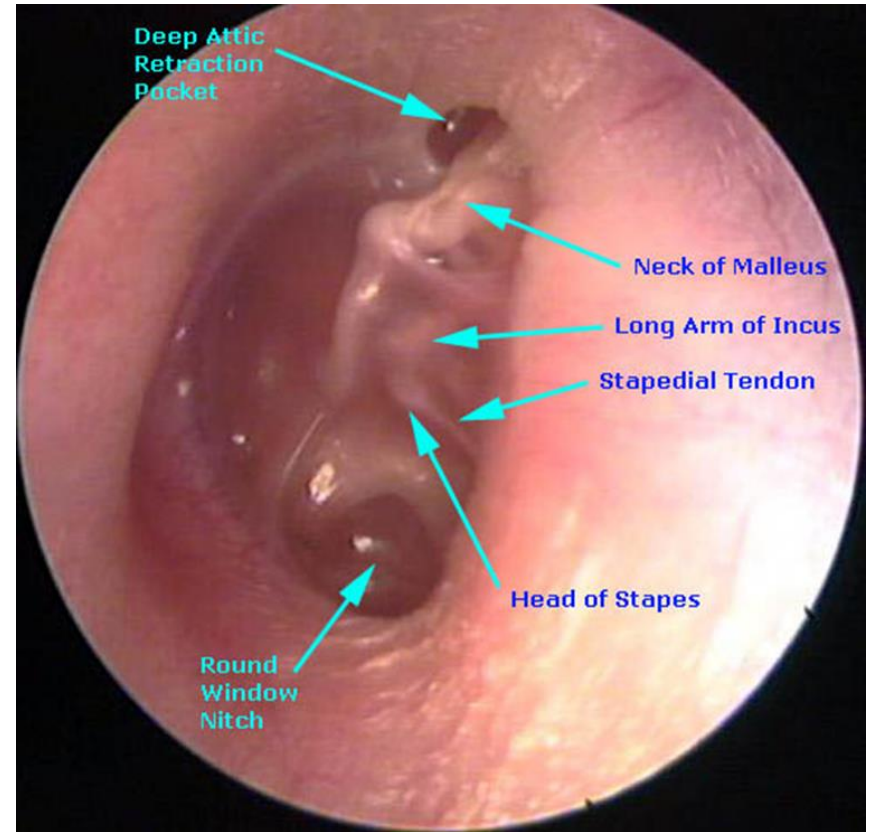

THANK YOU